

Trazados ECG

ECG varios 2011



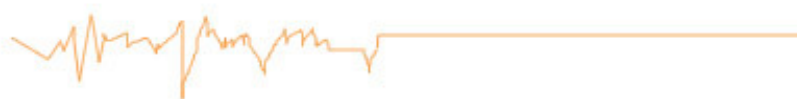

Dr. Alberto Estévez

- Hombre de 47 años portador de una severa miocardiopatía hipertrófica (Vean como se equivoca el software)



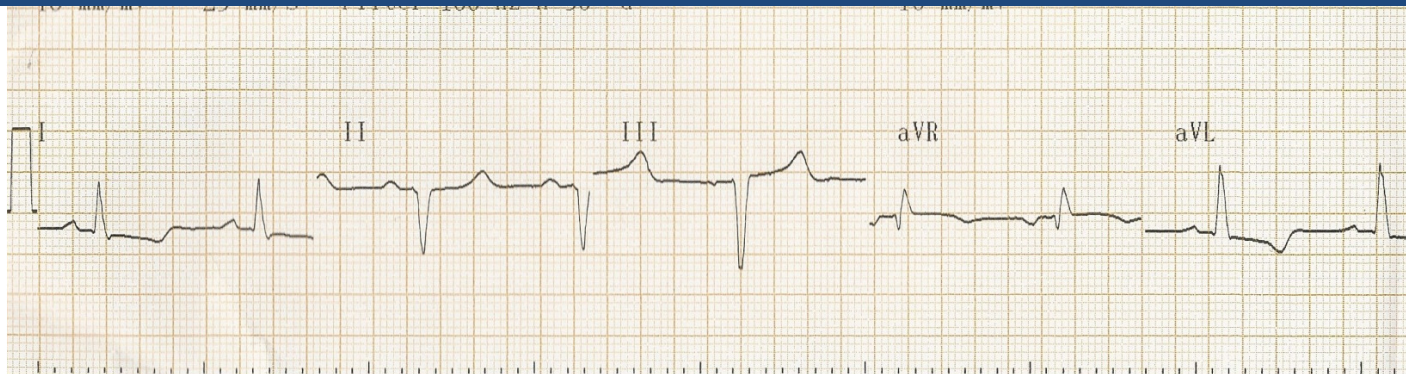

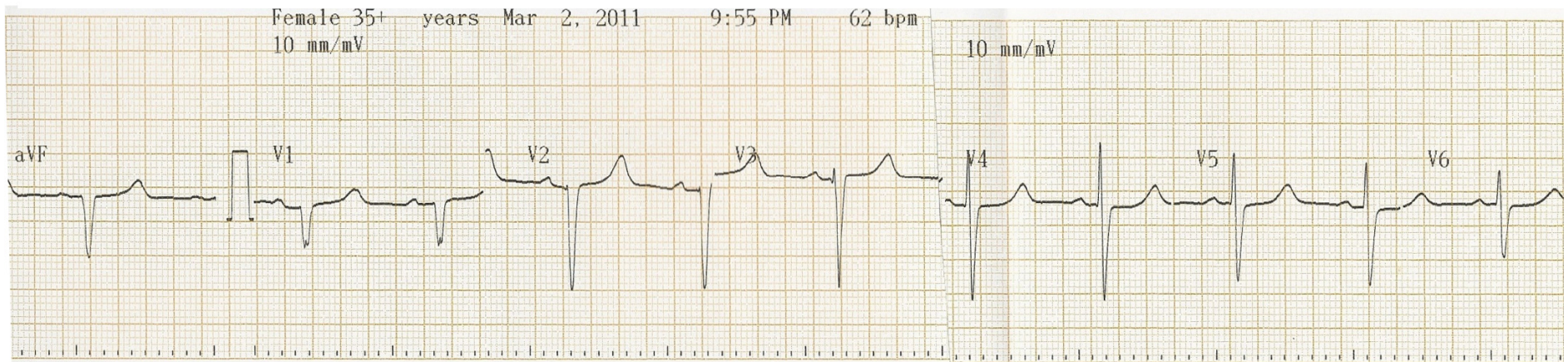

Name:	Mar 2, 2011	9:55 PM	1100 Sinus rhythm
ID:	Female 35+ years		3434 Septal myocardial infarction, age undetermined
			3634 Inferior myocardial infarction, age undetermined
Vent. rate	62 bpm		4564 Twave abnormality, possible lateral ischemia
PR int.	188 ms		8003 Consistent with pulmonary disease
QRS dur.	110 ms		9150 ** abnormal ECG **
QT/QTc int.	504/ 508 ms		
P/QRS/T axis	20/ -69/ 114 °		
RV5/SV1 amp.	0.720/ 0.605 mV		
RV5+SV1 amp.	1.325 mV		

- Hombre de 63 años, que un mes antes tuvo in IAM de pared inferior. Se practicó ACTP con stent a la ACD



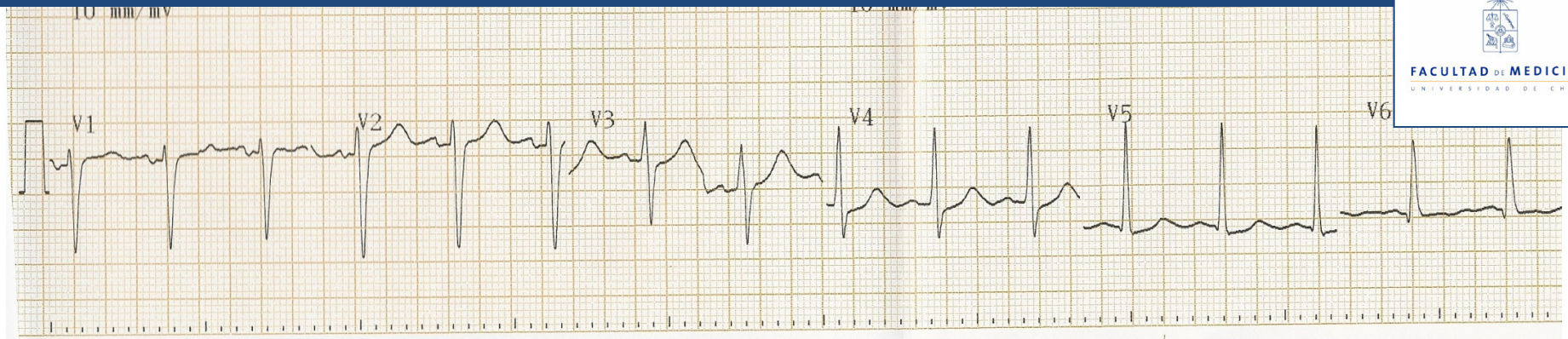

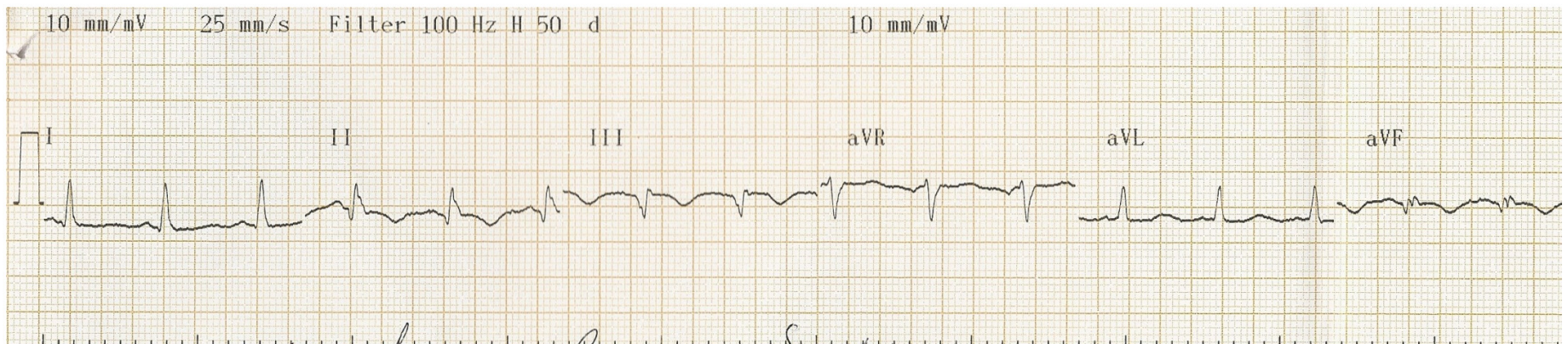

Name:	Mar 2, 2011	11:05 PM	1100 Sinus rhythm
ID:	Female 35+ years		4664 Twave abnormality, possible inferior ischemia
			9150 ** abnormal ECG **
Vent. rate	96 bpm		
PR int.	144 ms		
QRS dur.	106 ms		
QT/QTc int.	394/ 448 ms		
P/QRS/T axis	15/ -9/ 270 °		
RV5/SV1 amp.	1.475/ 1.245 mV		
RV5+SV1 amp.	2.720 mV		

- Mujer de 51 años operada en dos oportunidades de su válvula mitral. Al ECODC tiene una AI gigante. Mantiene ritmo sinusal



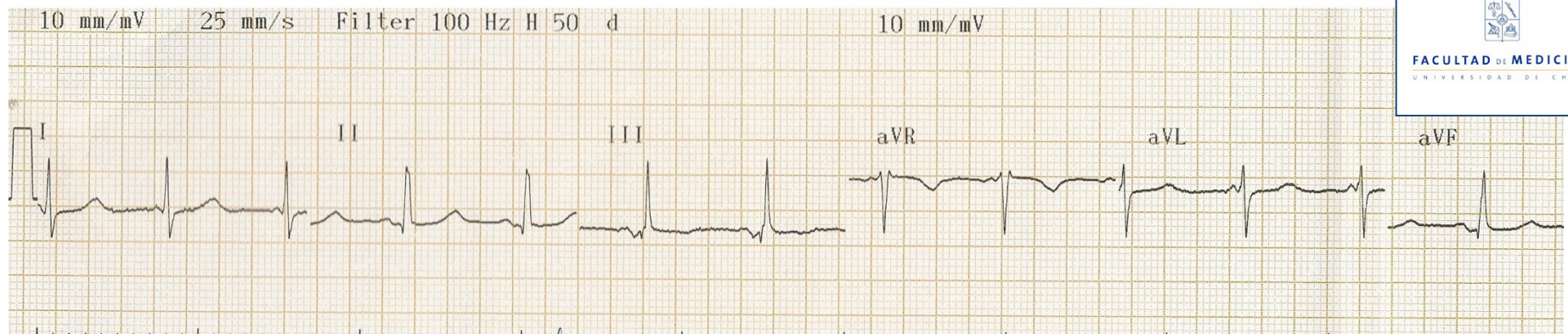

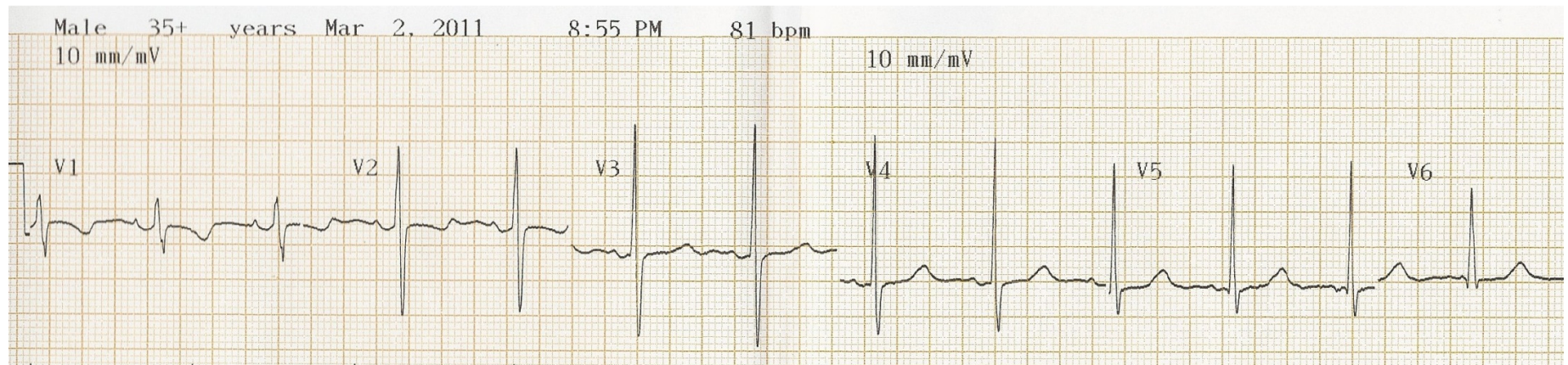

Name:	Male 35+ years	Mar 2, 2011 8:55 PM	1100 Sinus rhythm
ID:			4012 Moderate ST depression
			8304 Long QTc interval
			9150 ** abnormal ECG **
Vent. rate	81 bpm		
PR int.	120 ms		
QRS dur.	100 ms		
QT/QTc int.	426/ 463 ms		
P/QRS/T axis	90/ 66/ 56 °		
RV5/SV1 amp.	1.820/ 0.440 mV		
RV5+SV1 amp.	2.260 mV		

- Mujer de 64 años, hipertensa. Refiere palpitaciones RS con frecuentes ESSV aislados.BCRI



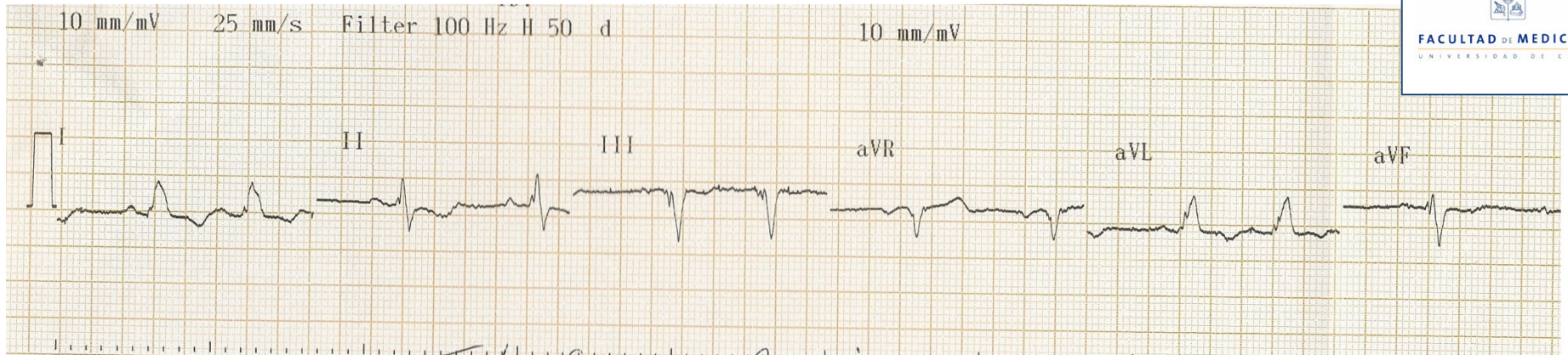

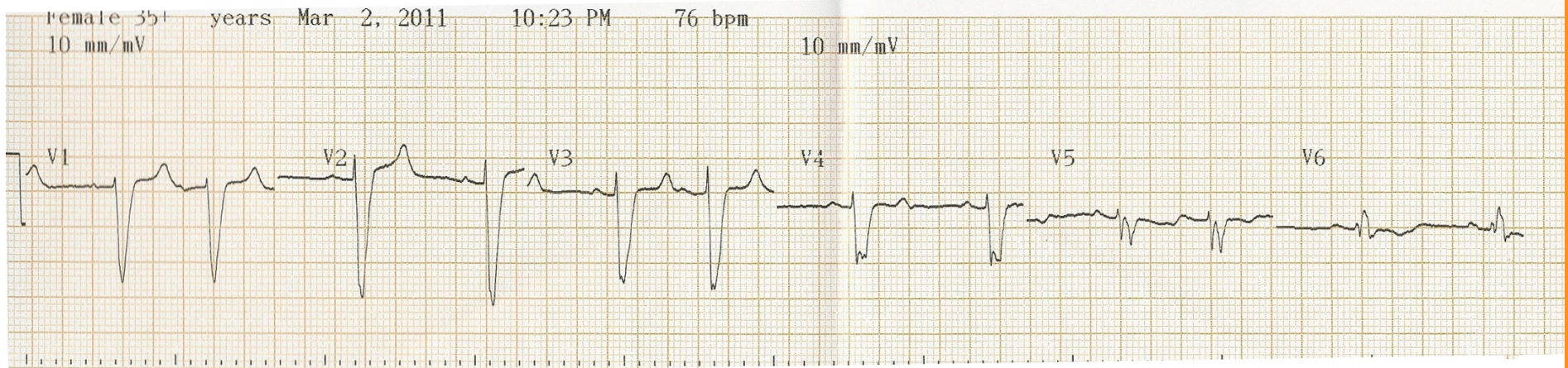

Name:	Female 35+ years	Mar 2, 2011 10:23 PM	1100 Sinus rhythm
ID:	Female 35+ years		1474 with frequent supraventricular premature complexes
Vent. rate	71 bpm		2550 Left bundle branch block
PR int.	156 ms		9150 ** abnormal ECG **
QRS dur.	146 ms		
QT/QTc int.	434/ 457 ms		
P/QRS/T axis	30/ -23/ 197 °		

- Hombre de 78 años. Hace 17 años tuvo un IAM y fue sometido a CRM
Es diabético en IRC con anemia.



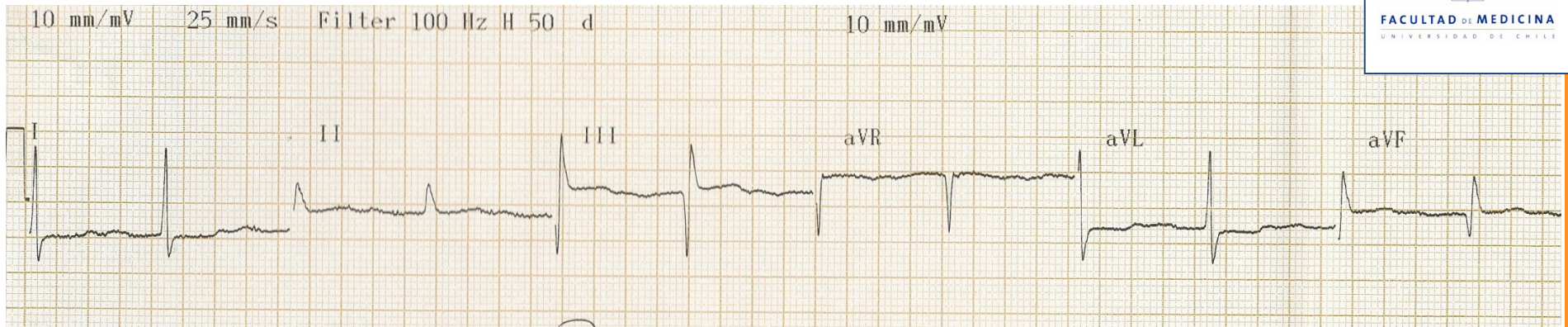

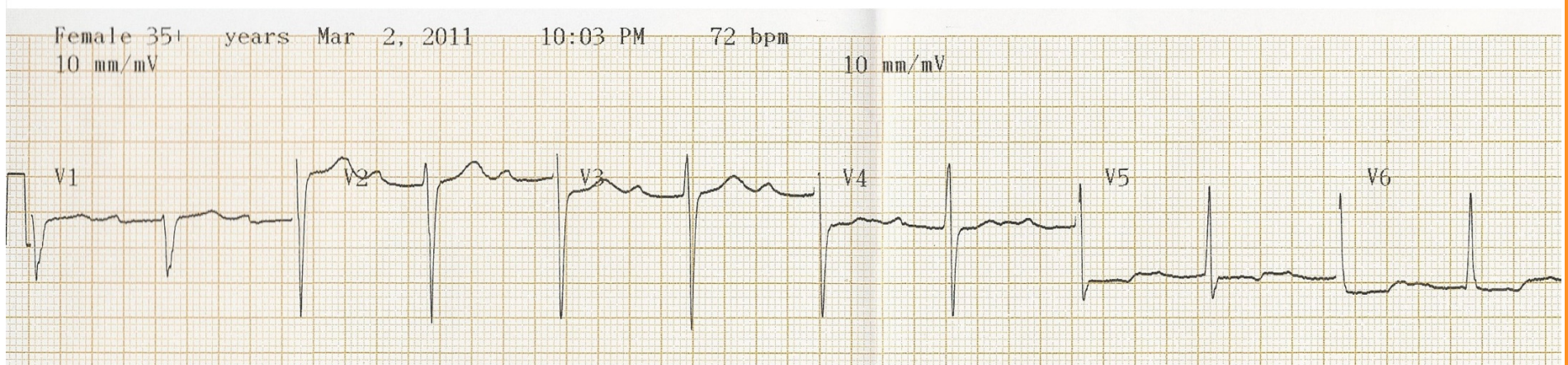

Name:	Female 35+ years	Mar 2, 2011 10:03 PM	1100 Sinus rhythm
ID:			2231 First degree AV block
			3633 Inferior myocardial infarction, probably old
			4011 Minimal ST depression
			9150 ** abnormal ECG **
Vent. rate	71 bpm		
PR int.	314 ms		
QRS dur.	110 ms		
QT/QTc int.	420/ 443 ms		